AIUM Image Library: Scrotal Ultrasound

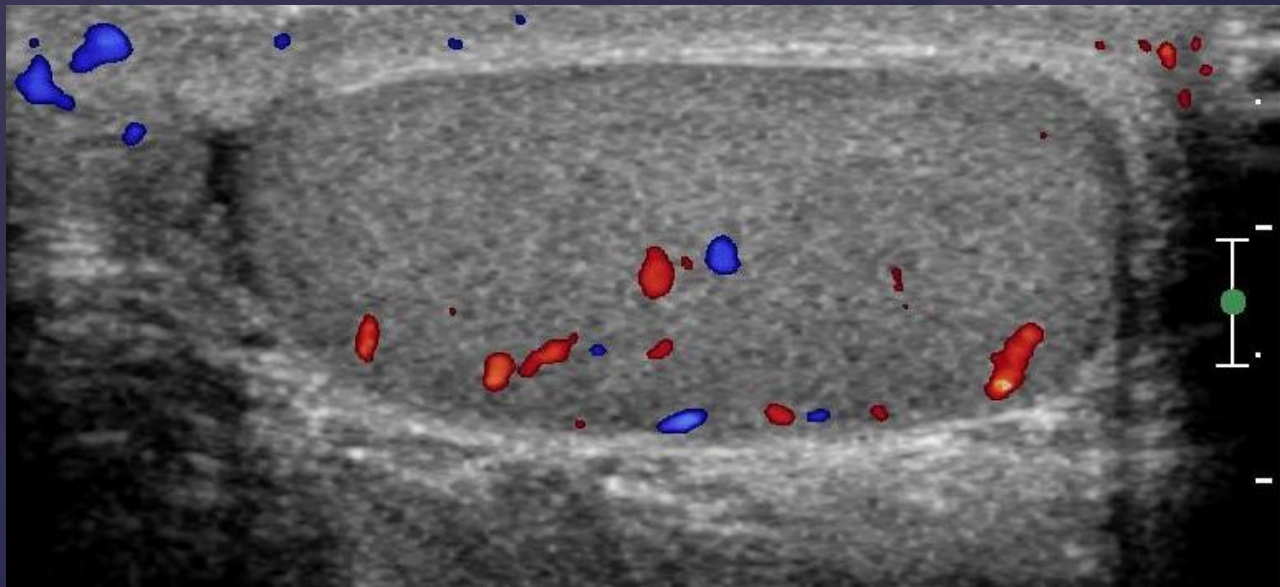

Testis



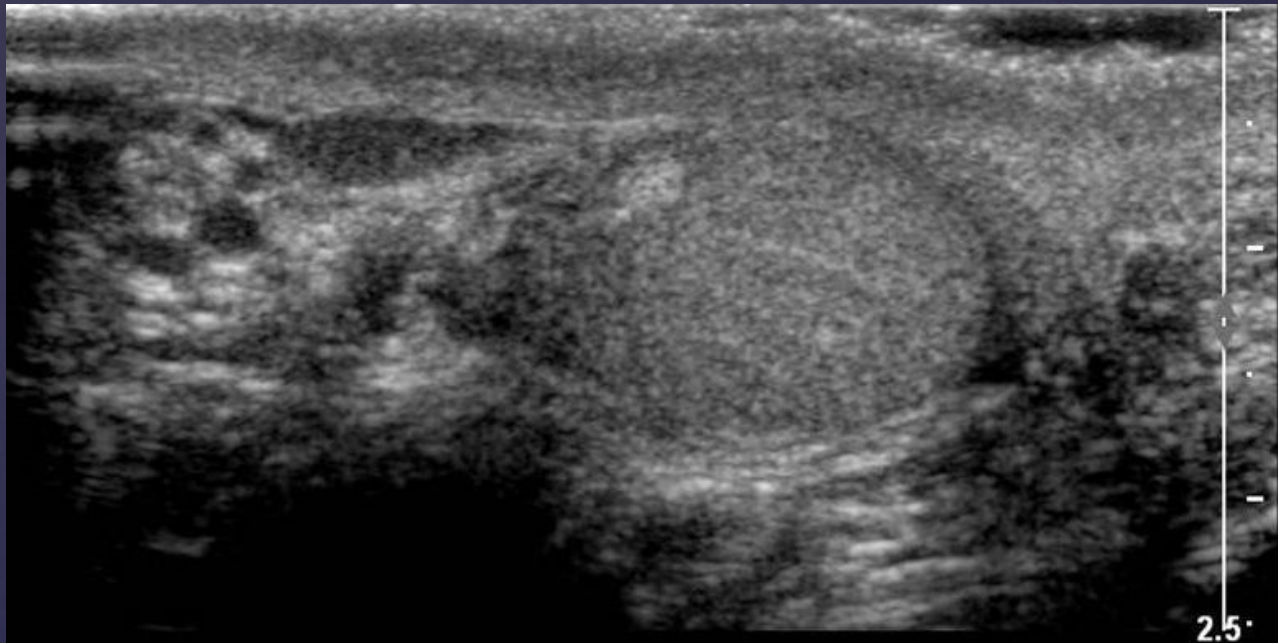

Transverse Superior View

Testis



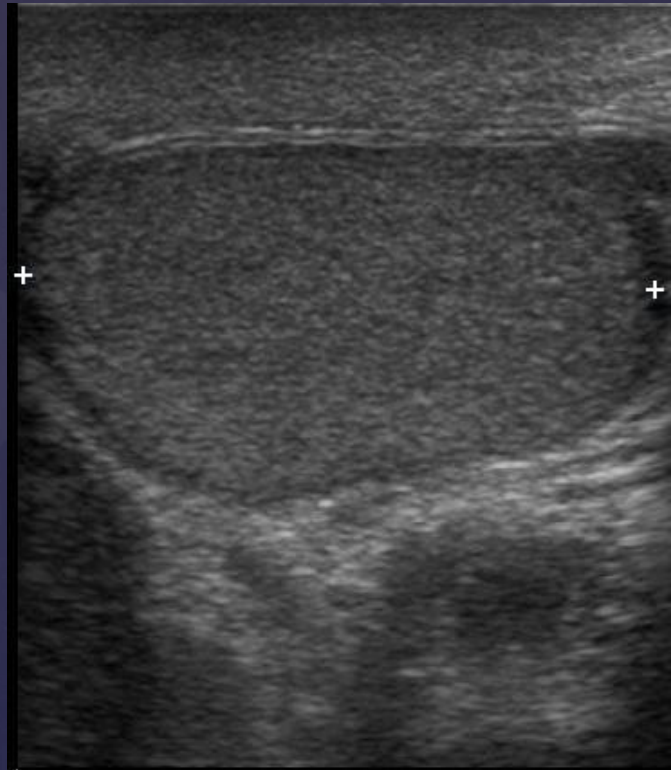

Transverse Mid View

Testis



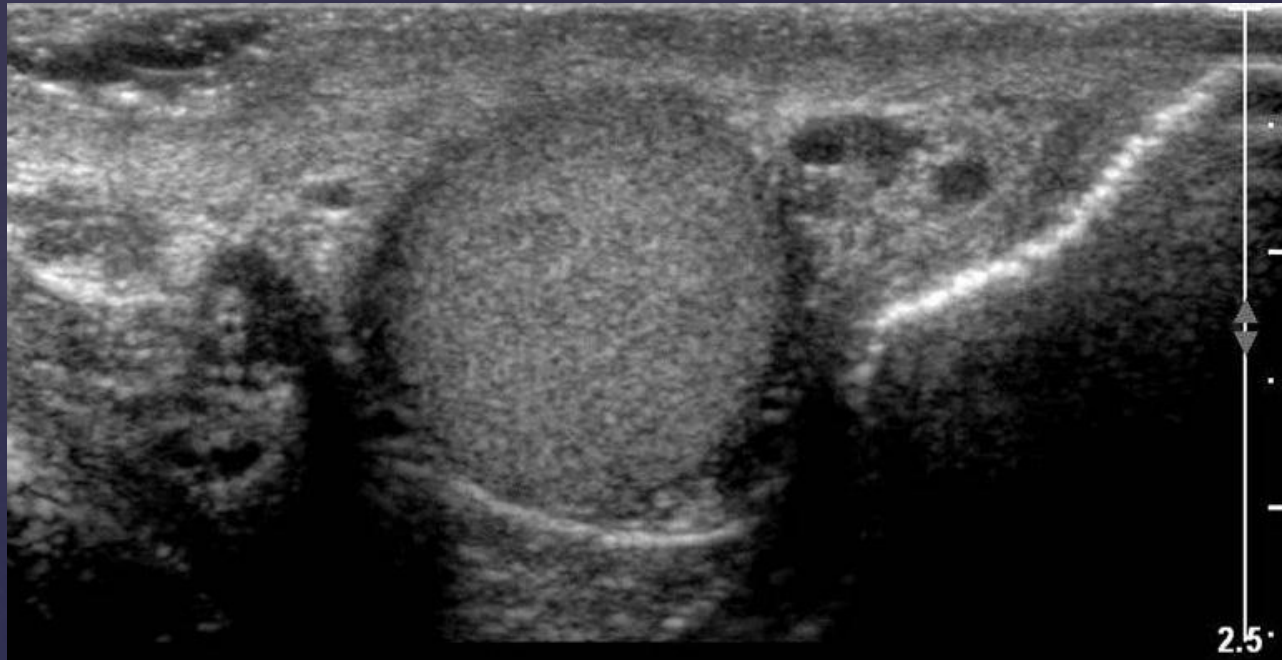

Transverse Inferior View

Testis



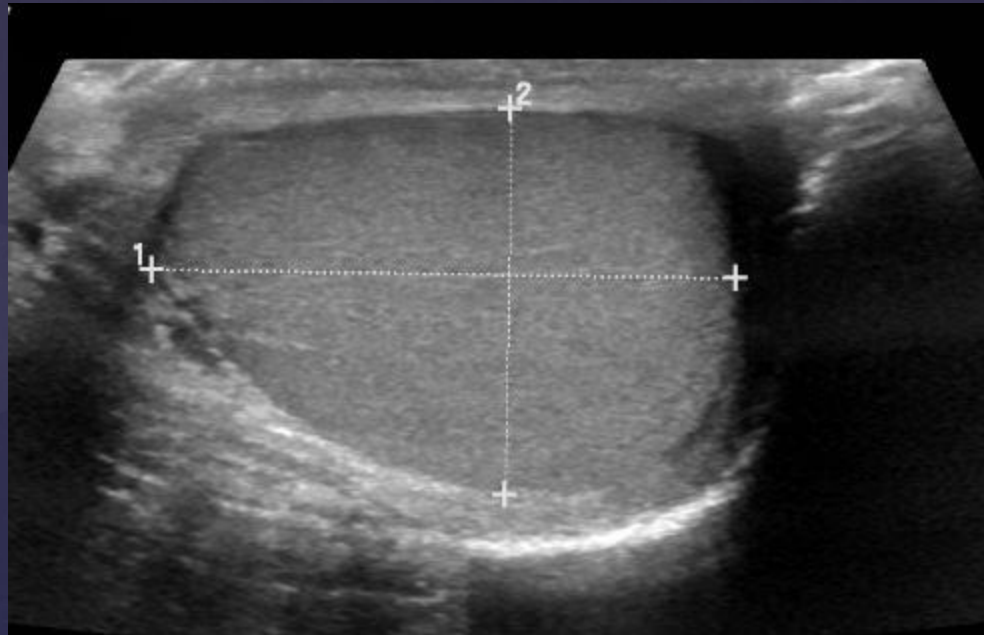

Longitudinal Central View

Testis



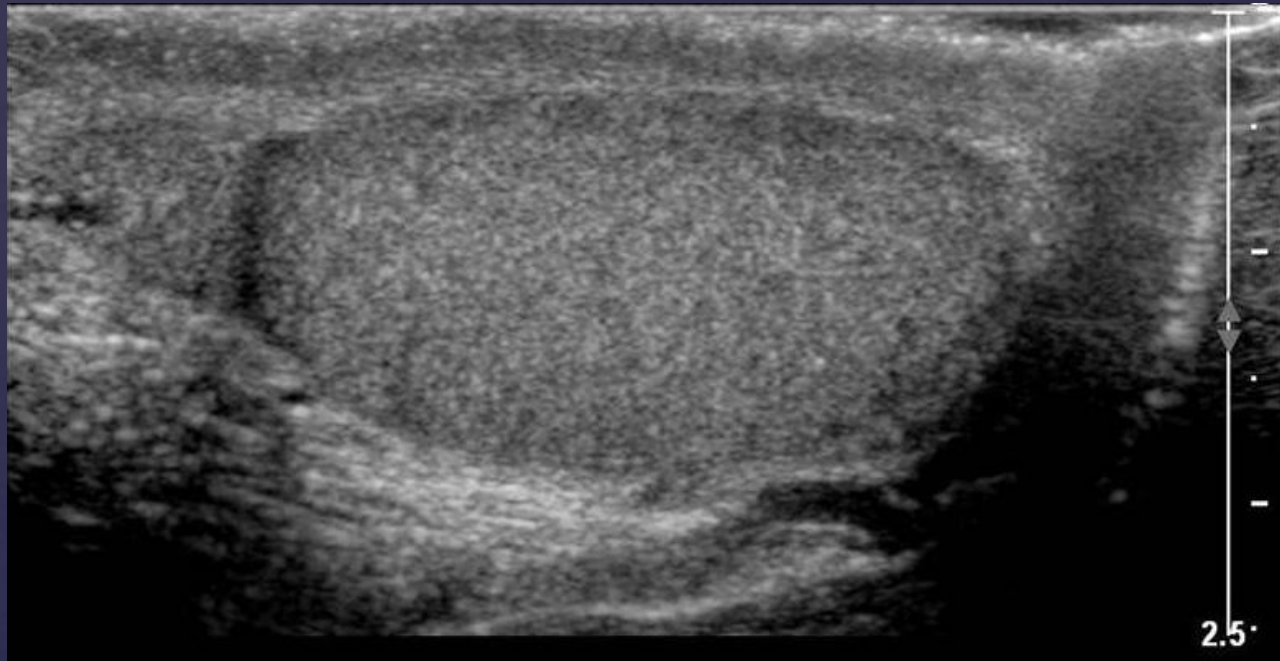

Longitudinal Medial View

Testis



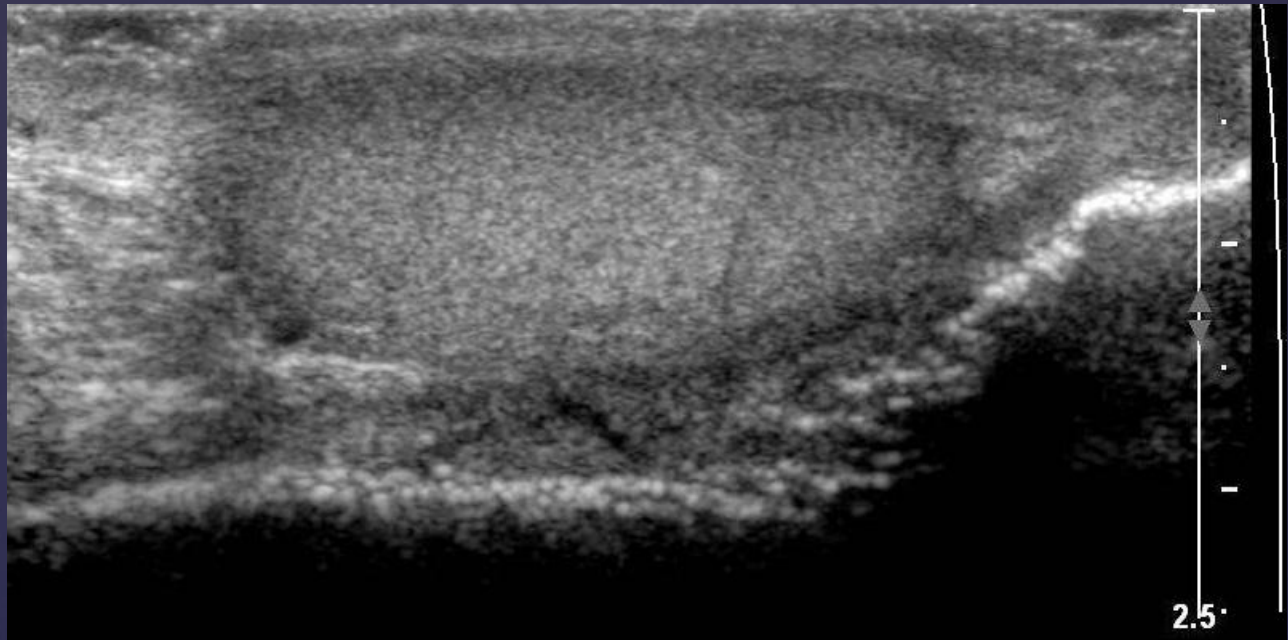

Longitudinal Lateral View

Epididymis: *Head*



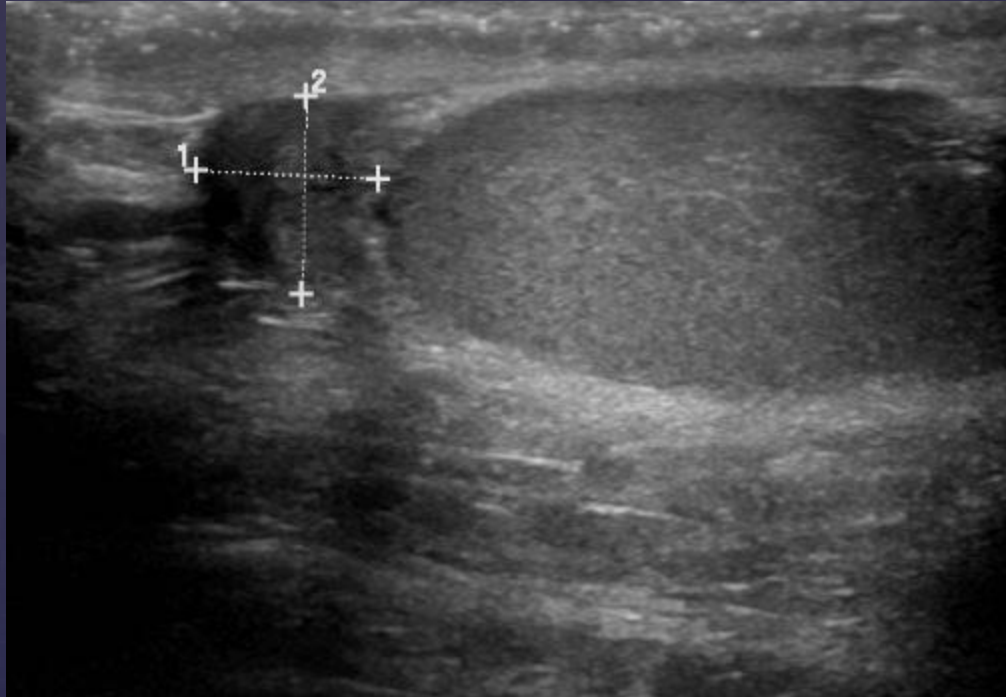

Longitudinal view

Epididymis: *Head*

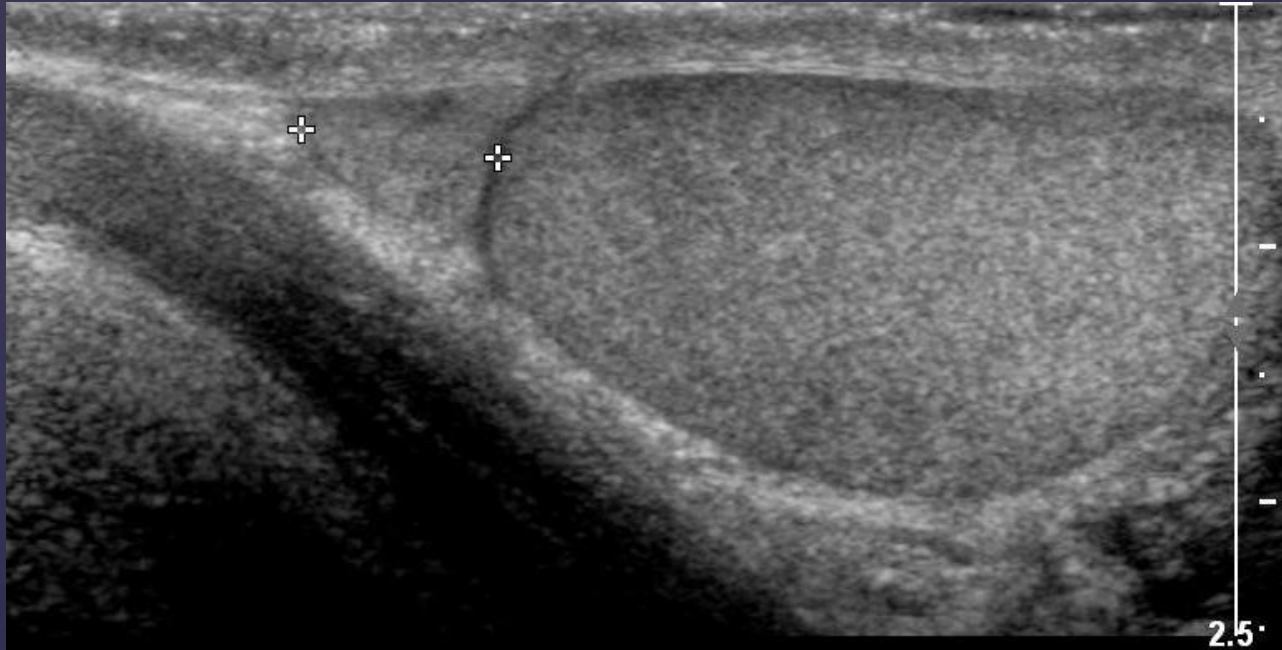

Transverse View

Epididymis: *Body & Tail*

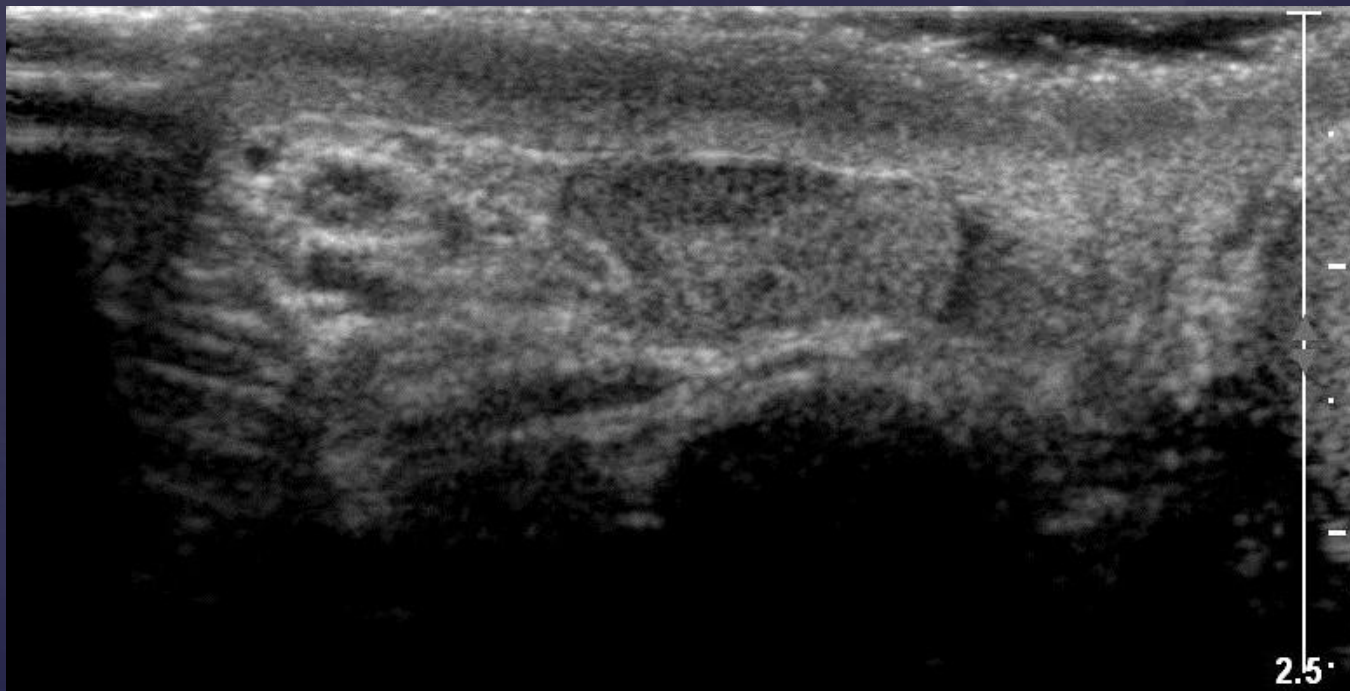

Compare Testes



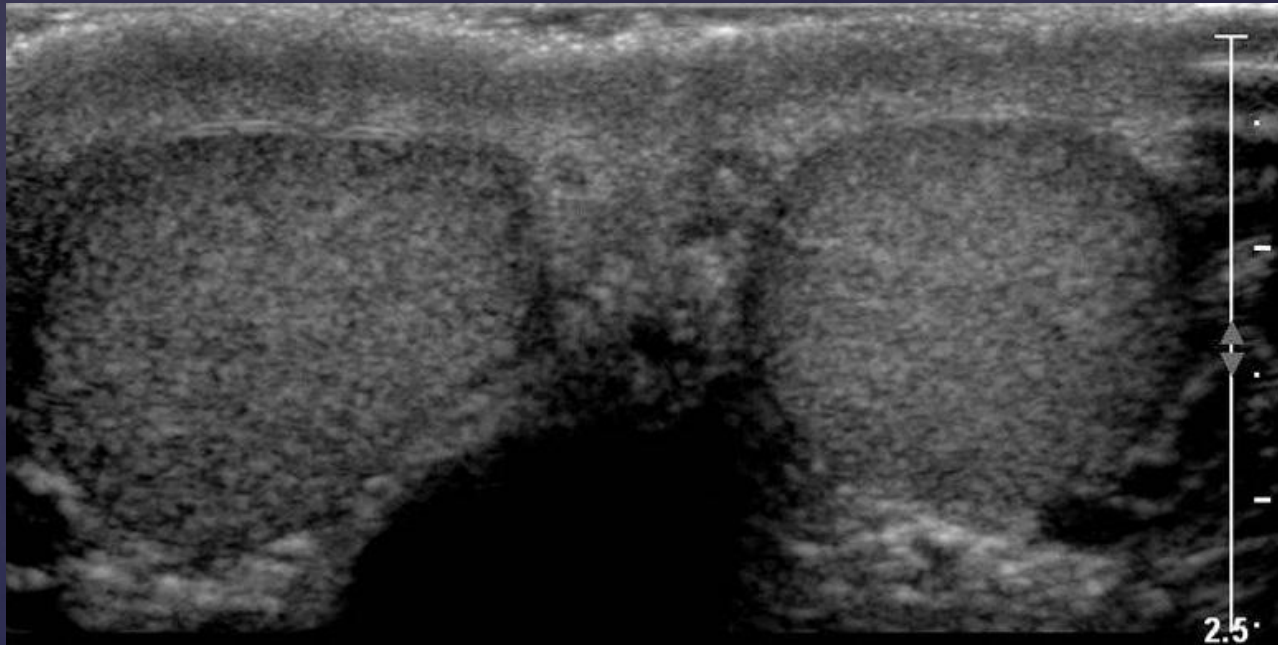

Gray Scale

Compare Testes



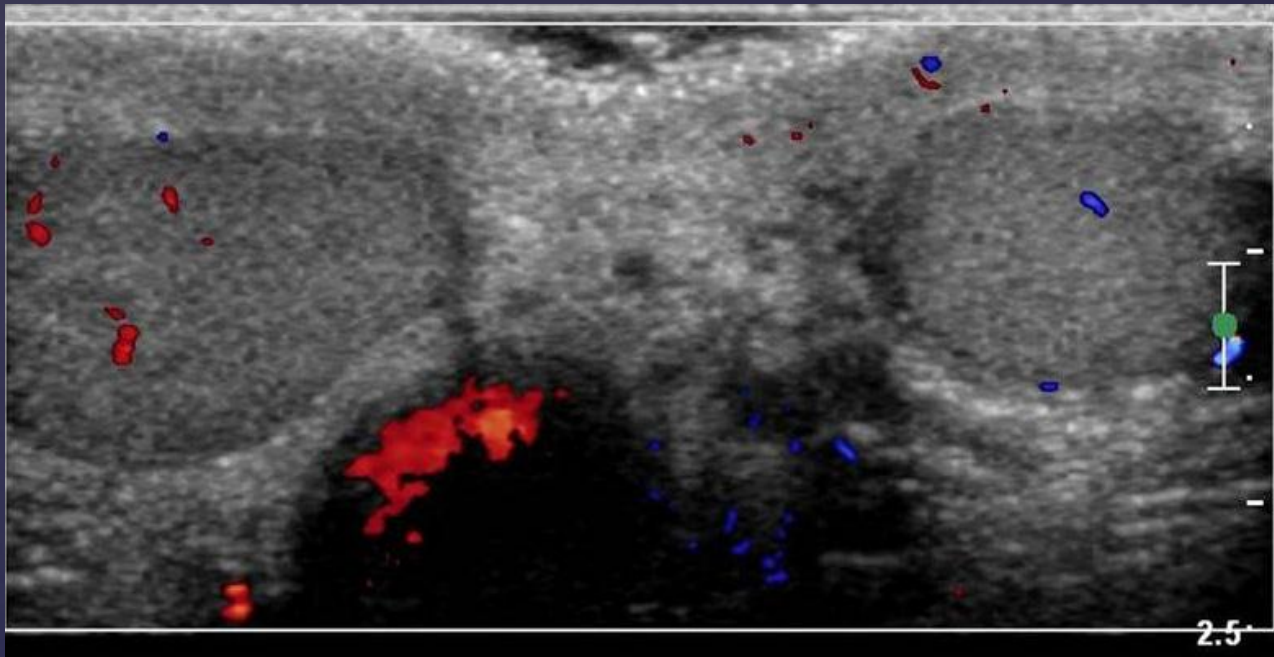

Color Doppler Imaging

Doppler Imaging



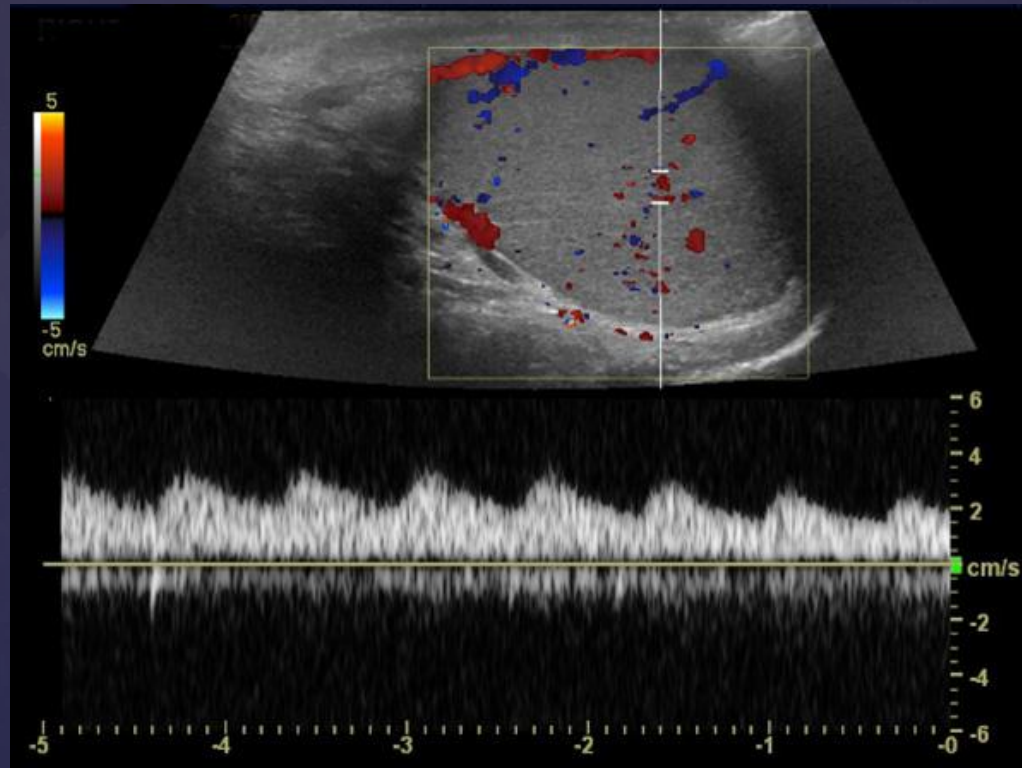

Spectral and Color/Power Doppler Imaging